

Mammographic Classification of Breast Lesions in Women: Advances and Challenges in Radiological Diagnostics

Authors:

Mphatso Eugene Fostino¹, Muhammad Sugun Maimelah¹, Anamika Tiwari¹, Amit Pratap Singh Chouhan¹, Ankush Verma¹, Vandana Singh^{2*}

¹Department of Radiology, Sharda School of Allied Health Sciences, Sharda University.

²Department of Microbiology, Sharda School of Allied Health Sciences, Sharda University.

***Corresponding Author:**

Vandana Singh

Article Received: 25-May-2024

Revised: 15-June-2024

Accepted: 05-July-2024

ABSTRACT:

Mammographic classification of breast lesions is a critical component of breast cancer screening and diagnosis, directly influencing clinical management and patient outcomes. Utilizing mammography, radiologists can identify and classify breast lesions into categories ranging from benign to highly suspicious for malignancy. The classification relies on the Breast Imaging Reporting and Data System (BI-RADS) which standardizes reporting and facilitates decision-making. Despite technological advancements, such as digital mammography and artificial intelligence (AI) integration, challenges persist, including variability in radiologist interpretation and limited sensitivity in dense breast tissue. The role of digital mammography and the impact of AI in enhancing diagnostic accuracy and reducing false positives. The incorporation of AI algorithms has shown promise in improving lesion detection, characterization, and consistency in classification, potentially addressing inter-observer variability. However, the adoption of AI in clinical practice requires robust validation and addressing ethical concerns regarding patient data privacy and algorithm transparency. The limitations of mammography, particularly in women with dense breast tissue, where the sensitivity of mammograms decreases, potentially leading to missed diagnoses. Alternative imaging modalities, such as ultrasound and magnetic resonance imaging (MRI), are examined as complementary tools in such cases. The integration of multi-modality imaging approaches can enhance diagnostic confidence and accuracy. Future directions in mammographic classification are highlighted, including the development of more sophisticated AI models, personalized screening protocols, and improved education and training for radiologists. Emphasizing a multidisciplinary approach and continued research in this field is essential for optimizing breast cancer screening programs and improving patient outcomes.

Keywords: *Mammography, Breast Lesions, BI-RADS, Radiology, Digital Mammography, Artificial Intelligence, Dense Breast Tissue, Diagnostic Accuracy, Breast Cancer Screening, Multi-modality Imaging.*

INTRODUCTION:

Breast cancer remains one of the leading causes of morbidity and mortality among women worldwide, making early detection and accurate diagnosis paramount for effective treatment and improved survival rates. Mammographic classification of breast lesions plays a crucial role in this process, serving as the cornerstone of breast cancer screening programs. This practice involves the use of mammography, a specialized medical imaging technique that utilizes low-dose X-rays to visualize the internal structure of the breast, enabling the identification and categorization of various breast abnormalities. Over the years, the Breast Imaging Reporting and Data System (BI-RADS), developed by the American College of Radiology, has become the standard framework for reporting mammographic findings,

offering a systematic approach to categorizing lesions based on their likelihood of malignancy. This system not only aids in standardizing the interpretation of mammograms across different radiologists and institutions but also assists in clinical decision-making, guiding subsequent diagnostic procedures and therapeutic interventions. Despite the progress made in mammographic technology and classification systems, several challenges persist.

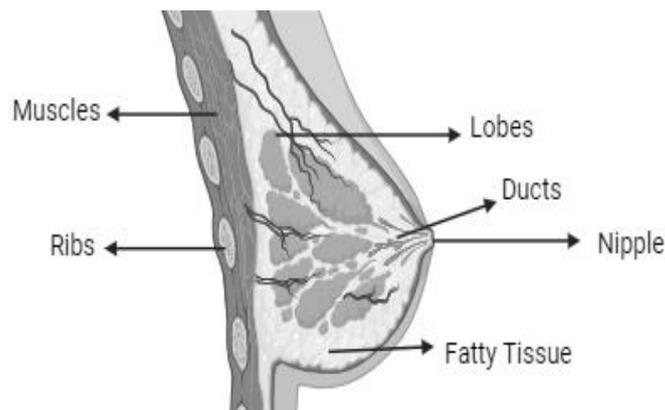

Fig: Showing the Anatomy of Breast

One of the primary issues is the variability in radiologist interpretation, which can lead to discrepancies in diagnosis and patient management. The subjective nature of reading mammograms, combined with factors such as the experience level of the radiologist and the quality of the imaging equipment, can contribute to inconsistent results. Furthermore, the sensitivity of mammography is significantly reduced in women with dense breast tissue, a condition that affects a substantial proportion of the female population. Dense breast tissue appears white on a mammogram, similar to how tumors appear, thereby obscuring potential malignancies and increasing the likelihood of missed diagnoses.

To address these challenges, recent advancements in digital mammography and the integration of artificial intelligence (AI) have shown promise in enhancing the accuracy and consistency of mammographic classification. Digital mammography, with its superior image quality and advanced features such as computer-aided detection (CAD), has improved the visualization of breast lesions, facilitating more accurate assessments. Moreover, AI algorithms, trained on large datasets of mammographic images, are increasingly being employed to assist radiologists in detecting and characterizing breast abnormalities. These AI systems can highlight suspicious areas, quantify lesion characteristics, and provide a second opinion, thereby reducing inter-observer variability and potentially increasing diagnostic accuracy. Despite the potential benefits, the integration of AI in clinical practice raises ethical concerns, particularly regarding data privacy and the transparency of AI algorithms. Ensuring that patient data is securely stored and used responsibly is critical, as is the need for AI systems to be interpretable and explainable to both clinicians and patients.

In addition to technological advancements, the limitations of mammography have led to the exploration of complementary imaging modalities such

as ultrasound and magnetic resonance imaging (MRI). Ultrasound is particularly useful in evaluating palpable masses and distinguishing cystic from solid lesions, while MRI offers high sensitivity in detecting breast cancer, especially in high-risk populations and those with dense breast tissue. The combined use of these modalities, often referred to as multi-modality imaging, can enhance diagnostic confidence and improve the overall accuracy of breast cancer detection. Future directions in mammographic classification include the development of more sophisticated AI models that can integrate data from various imaging modalities and patient information to provide a comprehensive assessment. Personalized screening protocols, tailored to an individual's risk factors and breast density, are also being investigated to optimize screening intervals and methods. Furthermore, ongoing education and training for radiologists in the latest advancements and techniques are essential for maintaining high standards of practice and ensuring that patients receive the best possible care. In conclusion, mammographic classification of breast lesions is a dynamic and evolving field that is integral to the early detection and management of breast cancer. While significant advancements have been made in improving the accuracy and consistency of mammographic assessments, challenges such as variability in interpretation and reduced sensitivity in dense breast tissue persist. The integration of digital mammography, AI, and complementary imaging modalities offers promising solutions, but ongoing research, ethical considerations, and education are essential to fully realize their potential and enhance patient outcomes.

Methodologies in Mammographic Classification:

Mammographic classification of breast lesions is a multifaceted process involving several sophisticated methodologies that have evolved significantly over the

years. This section delves into the principles of mammography, the transition from film to digital mammography, the role of the Breast Imaging Reporting and Data System (BI-RADS) in standardizing reporting, and the integration of computer-aided detection (CAD) and artificial intelligence (AI) to enhance diagnostic accuracy.

Principles of Mammography and Imaging Techniques:

Mammography employs low-dose X-ray technology to produce detailed images of the breast tissue, allowing radiologists to identify and evaluate abnormalities such as masses, calcifications, and architectural distortions. The primary goal of mammography is to detect early signs of breast cancer when treatment is most effective. Standard mammographic views include the medio-lateral oblique (MLO) and cranio-caudal (CC) views, which provide comprehensive visualization of the breast.

Evolution from Film to Digital Mammography:

The transition from film-based mammography to digital mammography has been a pivotal advancement in breast imaging. Digital mammography, also known as full-field digital mammography (FFDM), offers several advantages over film mammography, including improved image quality, enhanced contrast resolution, and the ability to manipulate images for better visualization of breast tissue. Digital systems also facilitate the storage, retrieval, and transmission of images, streamlining the workflow in radiology departments.

Role of BI-RADS in Standardizing Reporting:

The BI-RADS system, developed by the American College of Radiology, provides a standardized framework for reporting mammographic findings. BI-RADS categorizes breast lesions into seven assessment categories, ranging from 0 (incomplete) to 6 (known biopsy-proven malignancy). This classification system aids radiologists in communicating findings consistently, guiding clinical management decisions, and facilitating research and quality assurance. Each BI-RADS category is associated with specific recommendations for follow-up or intervention, ensuring a systematic approach to patient care.

Integration of Computer-Aided Detection (CAD):

Computer-aided detection (CAD) systems are designed to assist radiologists by highlighting suspicious areas on mammograms that may require further evaluation. CAD algorithms analyze mammographic images and mark potential abnormalities, such as masses and micro-calcifications, which might be overlooked by radiologists. Although CAD has been shown to

increase the detection rate of breast cancer, it also has a higher false-positive rate, necessitating careful interpretation by experienced radiologists.

Advancements in Artificial Intelligence (AI):

The integration of artificial intelligence (AI) into mammographic classification represents a significant leap forward in breast imaging. AI algorithms, particularly those based on deep learning, have demonstrated remarkable proficiency in detecting and classifying breast lesions. These algorithms are trained on large datasets of annotated mammographic images, enabling them to recognize complex patterns and subtle features indicative of malignancy. AI systems can provide quantitative assessments of lesion characteristics, such as shape, margin, and density, and offer probability scores for malignancy, aiding radiologists in their diagnostic decision-making process.

Clinical Application and Validation of AI:

The clinical application of AI in mammographic classification necessitates rigorous validation to ensure accuracy, reliability, and generalizability across diverse populations and imaging settings. Prospective studies and clinical trials are essential to evaluate the performance of AI systems in real-world scenarios and to determine their impact on diagnostic outcomes. Additionally, addressing ethical considerations, such as data privacy and algorithm transparency, is crucial for gaining the trust of both clinicians and patients.

Advancements in Radiological Diagnostics:

The field of radiological diagnostics has witnessed significant advancements over the past few decades, particularly in the realm of mammographic classification of breast lesions. These advancements have revolutionized breast cancer screening and diagnosis, enhancing accuracy, reducing false positives, and improving patient outcomes. This section explores key developments in digital mammography, the integration of artificial intelligence (AI), the role of computer-aided detection (CAD), and the impact of advanced imaging modalities.

Digital Mammography: Benefits and Technological Advancements:

Digital mammography, or full-field digital mammography (FFDM), has emerged as a superior alternative to traditional film mammography. The primary benefits of digital mammography include higher image resolution, better contrast, and the ability to manipulate images for enhanced visualization. These improvements facilitate the detection of subtle lesions and microcalcifications that might be missed on film mammograms. Additionally, digital mammography allows for easier storage, retrieval, and

sharing of images, improving workflow efficiency and enabling more effective tele-radiology practices.

One notable advancement within digital mammography is digital breast tomosynthesis (DBT), also known as 3D mammography. DBT provides a three-dimensional view of the breast by capturing multiple slices of the breast tissue at different angles. This technique reduces the issue of tissue overlap, which can obscure lesions in traditional 2D mammography, thereby increasing the detection rates of invasive cancers and reducing recall rates for additional imaging.

Integration of Artificial Intelligence (AI):

The integration of AI into mammographic diagnostics represents a transformative shift in the field. AI algorithms, particularly those based on deep learning, have shown remarkable capabilities in analyzing mammographic images with high precision. These algorithms are trained on extensive datasets of annotated images, learning to identify patterns and features associated with malignancies.

AI in mammography offers several advantages:

- **Enhanced Detection and Classification:** AI systems can detect subtle abnormalities that may be overlooked by radiologists, improving early detection rates.
- **Consistency and Standardization:** AI reduces inter-observer variability, ensuring more consistent and standardized interpretations of mammograms.
- **Efficiency:** AI can quickly analyze large volumes of mammographic data, speeding up the diagnostic process and allowing radiologists to focus on complex cases.

Recent studies have demonstrated that AI can perform on par with, or even exceed, the accuracy of experienced radiologists in detecting breast cancer. AI algorithms can also provide risk scores and detailed assessments of lesion characteristics, aiding in more informed clinical decision-making.

Role of Computer-Aided Detection (CAD):

Computer-aided detection (CAD) systems have been integrated into mammographic practice to assist radiologists by highlighting suspicious areas that warrant further evaluation. CAD algorithms analyze mammographic images to identify potential lesions, such as masses and micro-calcifications. While CAD has increased the detection rate of breast cancers, its high false-positive rate has been a drawback, necessitating careful interpretation by radiologists to avoid unnecessary biopsies and patient anxiety.

The combination of CAD with digital mammography and AI technologies has shown promise in improving the overall diagnostic performance, offering a synergistic approach to breast cancer screening.

Advanced Imaging Modalities:

In addition to digital mammography and AI, advanced imaging modalities such as ultrasound and magnetic resonance imaging (MRI) have enhanced the diagnostic capabilities in breast imaging:

- **Ultrasound:** Often used as a complementary tool to mammography, ultrasound is particularly effective in differentiating cystic from solid lesions and evaluating palpable masses. It is also useful in guiding biopsies and assessing the extent of known malignancies.
- **MRI:** Breast MRI offers high sensitivity in detecting breast cancer, especially in high-risk populations and women with dense breast tissue. MRI provides detailed images of breast tissue, allowing for better characterization of lesions and assessment of the extent of disease.

The integration of these modalities into a multi-modality imaging approach allows for a more comprehensive evaluation of breast lesions, improving diagnostic accuracy and confidence.

Future Directions and Innovations:

The future of radiological diagnostics in mammography is poised for further advancements. Key areas of focus include:

- **Development of More Sophisticated AI Models:** Ongoing research aims to create AI algorithms that can integrate data from various imaging modalities and patient-specific information, offering a holistic assessment of breast health.
- **Personalized Screening Protocols:** Tailoring screening strategies based on an individual's risk factors, breast density, and genetic predispositions can optimize the effectiveness of breast cancer screening programs.
- **Enhanced Training and Education:** Continued education and training for radiologists in the latest advancements and techniques are essential for maintaining high standards of practice and ensuring the effective implementation of new technologies.

Challenges in Mammographic Classification:

Mammographic classification of breast lesions, while pivotal in breast cancer detection, faces several challenges that impact diagnostic accuracy, clinical decision-making, and patient outcomes. This section examines key challenges including variability in interpretation, limitations in sensitivity, ethical considerations in AI integration, and the need for complementary imaging modalities.

Variability in Radiologist Interpretation

One of the primary challenges in mammographic classification is the variability in interpretation among radiologists. Mammograms can present with subtle features that require experienced judgment to distinguish between benign and malignant lesions. Factors influencing interpretation include the radiologist's expertise, fatigue, and subjective

interpretation of mammographic findings. This variability can lead to discrepancies in diagnosis and treatment recommendations, affecting patient care and outcomes.

Limitations in Sensitivity, Particularly in Dense Breast Tissue:

Dense breast tissue poses a significant challenge in mammographic classification. Dense breast tissue appears white on mammograms, similar to cancerous lesions, making it difficult to distinguish between normal tissue and potential abnormalities. As a result, mammography has reduced sensitivity in detecting cancers in women with dense breasts, potentially leading to missed diagnoses or delayed detection. Alternative imaging modalities such as ultrasound and MRI are often employed as supplementary tools to improve sensitivity in this population.

Ethical Considerations in AI Integration

The integration of artificial intelligence (AI) into mammographic classification brings ethical considerations regarding patient data privacy, algorithm transparency, and the impact on clinical practice. AI algorithms rely on vast amounts of patient data for training and validation, raising concerns about data security and confidentiality. Additionally, ensuring the transparency of AI algorithms is crucial for radiologists and patients to understand how decisions are made and to trust AI-driven diagnostic outputs. Ethical guidelines and regulatory frameworks are essential to govern the responsible use of AI in healthcare and mitigate potential biases or errors.

Need for Complementary Imaging Modalities

Despite advancements in mammographic technology, no single imaging modality is perfect for detecting all types of breast lesions. While mammography remains the gold standard for breast cancer screening, complementary imaging modalities such as ultrasound and MRI play critical roles in evaluating suspicious findings, characterizing lesions, and guiding biopsy procedures. The integration of multi-modality imaging approaches enhances diagnostic accuracy and provides a comprehensive evaluation of breast health, particularly in cases where mammography alone may be inconclusive.

Challenges in Implementation and Adoption of New Technologies

The adoption of new technologies, including digital mammography, AI algorithms, and advanced imaging modalities, poses logistical and financial challenges for healthcare institutions. Upgrading to digital mammography requires significant investment in equipment and infrastructure, while the integration of AI necessitates training healthcare professionals and adapting clinical workflows. Moreover, disparities in access to these technologies between urban and rural

healthcare settings can exacerbate inequalities in breast cancer screening and diagnosis.

Complementary Imaging Modalities:

Breast cancer diagnosis often requires a multimodal approach, integrating various imaging techniques to enhance sensitivity, specificity, and overall diagnostic accuracy. This section explores the role and benefits of complementary imaging modalities such as ultrasound and magnetic resonance imaging (MRI) in conjunction with mammography.

Ultrasound Imaging

Ultrasound is a widely used complementary imaging modality in breast cancer diagnosis, offering several distinct advantages:

- **Characterization of Breast Lesions:** Ultrasound can differentiate between solid and cystic lesions, providing additional information to supplement mammographic findings.
- **Guidance for Biopsy:** Ultrasound-guided biopsy is valuable for targeting suspicious areas identified on mammography or clinical examination, facilitating accurate tissue sampling.
- **Evaluation of Dense Breast Tissue:** In women with dense breast tissue where mammography may be less sensitive, ultrasound can detect lesions that are not visible on mammograms alone.

Despite these benefits, ultrasound has limitations such as operator dependence and variability in image interpretation. Training and experience are crucial for radiologists to optimize the diagnostic utility of ultrasound in breast imaging.

Magnetic Resonance Imaging (MRI)

MRI is another powerful tool in the armamentarium of breast imaging, particularly in specific clinical scenarios:

- **High Sensitivity:** MRI offers superior sensitivity in detecting breast cancer, especially in women at high risk or those with dense breast tissue.
- **Multi-parametric Assessment:** MRI provides multi-parametric imaging, including dynamic contrast enhancement, diffusion-weighted imaging, and spectroscopy, allowing for detailed characterization of breast lesions.
- **Evaluation of Tumor Extent:** MRI is valuable for assessing the extent of disease, particularly in planning surgical interventions and evaluating response to neoadjuvant therapy.

However, MRI also has drawbacks, such as lower specificity compared to mammography and increased cost and resource utilization. It is often reserved for specific indications where its benefits outweigh these limitations.

Combined Approach: Multi-Modality Imaging:

The integration of multiple imaging modalities, known as multi-modality imaging, capitalizes on the strengths

of each technique while compensating for their individual limitations:

- **Improved Diagnostic Accuracy:** Combining mammography with ultrasound or MRI enhances the detection and characterization of breast lesions, reducing false positives and negatives.
- **Comprehensive Evaluation:** Multi-modality imaging provides a comprehensive evaluation of breast health, allowing radiologists to make more informed decisions regarding patient management.
- **Guidance for Treatment Planning:** The combination of imaging modalities helps in planning and monitoring treatment strategies, ensuring personalized care based on the specific characteristics of each patient's breast lesions.

Clinical Considerations and Integration

The selection of imaging modalities in breast cancer diagnosis is guided by clinical indications, patient factors (e.g., breast density, risk status), and institutional capabilities. Radiologists play a pivotal role in interpreting findings from multiple imaging modalities and integrating these results into a cohesive diagnostic assessment. Collaboration among radiologists, oncologists, and surgeons is essential for optimizing patient care and treatment outcomes.

Future Directions and Innovations:

The future of mammographic classification is poised for transformative advancements driven by technological innovation, personalized medicine approaches, and enhanced integration of artificial intelligence (AI). This section explores emerging trends and potential developments that are shaping the future landscape of breast cancer screening and diagnosis.

Development of AI-driven Diagnostic Models

Artificial intelligence (AI) holds immense potential to revolutionize mammographic classification by enhancing accuracy, efficiency, and consistency in detecting and characterizing breast lesions:

- **Deep Learning Algorithms:** AI algorithms, particularly those based on deep learning, are being developed to analyze mammographic images with unprecedented precision. These algorithms can detect subtle patterns and features indicative of breast cancer, potentially surpassing human performance in certain aspects of image interpretation.
- **Integration with Multi-Modal Data:** Future AI models may integrate data from multiple imaging modalities (e.g., mammography, ultrasound, MRI) along with clinical and genomic data to provide comprehensive assessments of breast health. This holistic approach could enable personalized risk stratification and tailored screening protocols based on individual patient profiles.

Personalized Screening Protocols

Advancements in genomic profiling and risk assessment tools are paving the way for personalized breast cancer screening protocols:

- **Genetic Biomarkers:** Genetic testing for breast cancer susceptibility genes (e.g., BRCA1/2) can identify individuals at increased risk of developing breast cancer. Incorporating genetic biomarkers into screening algorithms may allow for earlier detection and more targeted interventions.
- **Risk-Adapted Screening Intervals:** Tailoring screening intervals and modalities based on a woman's risk factors, breast density, and genetic predisposition could optimize the effectiveness of breast cancer screening programs while minimizing unnecessary procedures in low-risk populations.

Enhanced Imaging Technologies:

Continued advancements in imaging technologies are expanding the diagnostic capabilities of mammography:

- **Digital Breast Tomosynthesis (DBT):** 3D mammography, or DBT, offers improved visualization of breast tissue and enhanced detection of lesions, particularly in women with dense breasts. Future enhancements in DBT technology may further refine its performance and clinical utility.
- **Functional and Molecular Imaging:** Developing functional imaging techniques, such as diffusion-weighted imaging and spectroscopy, could provide valuable insights into the biological characteristics of breast lesions, aiding in their characterization and treatment planning.

Ethical and Regulatory Considerations:

As AI and personalized medicine approaches become integral to mammographic classification, addressing ethical and regulatory challenges is paramount:

- **Data Privacy and Security:** Ensuring robust data privacy measures to protect patient information used in AI algorithms is critical for maintaining trust and compliance with regulatory standards.
- **Algorithm Transparency and Interpretability:** Enhancing transparency and interpretability of AI models is essential for radiologists and clinicians to understand and trust AI-driven diagnostic outputs. Clear guidelines and standards are needed to validate AI technologies and ensure their safe and effective implementation in clinical practice.

Collaborative Research and Implementation:

Collaboration among multidisciplinary teams, including radiologists, oncologists, geneticists, and computer scientists, will be essential to drive forward these innovations:

- **Clinical Validation and Adoption:** Conducting rigorous clinical trials and real-world studies to

validate the effectiveness and clinical impact of new technologies before widespread adoption.

- **Education and Training:** Providing ongoing education and training programs for healthcare professionals to equip them with the skills and knowledge required to effectively utilize advanced imaging technologies and AI tools in clinical practice.

CONCLUSION:

The evolution of mammographic classification of breast lesions represents a dynamic intersection of technological innovation, clinical expertise, and patient-centric care. From the early days of film mammography to the era of digital imaging and artificial intelligence (AI), significant strides have been made in improving the accuracy, efficiency, and consistency of breast cancer detection and diagnosis. Digital mammography has enhanced image quality and workflow efficiency, while AI algorithms, particularly those based on deep learning, show promising capabilities in detecting subtle abnormalities and reducing variability in interpretation. The integration of AI with multi-modal data, including genetic and clinical information, holds potential for personalized screening protocols that optimize detection rates while minimizing unnecessary interventions. However, challenges such as variability in radiologist interpretation, limitations in sensitivity for dense breast tissue, and ethical considerations in AI deployment remain pertinent. Addressing these challenges requires ongoing research, collaboration across disciplines, and adherence to ethical standards to ensure patient safety and data privacy. Looking ahead, future innovations in imaging technologies, such as advanced MRI techniques and functional imaging modalities, coupled with continued advancements in AI, will further refine our ability to detect and characterize breast lesions with precision. Education and training for healthcare professionals will be crucial in maximizing the benefits of these technologies and translating research findings into clinical practice. Ultimately, by embracing these advancements and navigating the challenges thoughtfully, we can aspire to achieve earlier detection, personalized treatment strategies, and improved outcomes for women facing the challenges of breast cancer worldwide.

REFERENCES:

1. Taskin, F., Durum, Y., Soyder, A. and Unsal, A., 2017. Review and management of breast lesions detected with breast tomosynthesis but not visible on mammography and ultrasonography. *Acta Radiologica*, 58(12), pp.1442-1447.
2. Feder, J.M., de Paredes, E.S., Hogge, J.P. and Wilken, J.J., 1999. Unusual breast lesions: radiologic-pathologic correlation. *Radiographics*, 19(suppl_1), pp.S11-S26.
3. Malur, S., Wurdinger, S., Moritz, A., Michels, W. and Schneider, A., 2000. Comparison of written reports of mammography, sonography and magnetic resonance mammography for preoperative evaluation of breast lesions, with special emphasis on magnetic resonance mammography. *Breast Cancer Research*, 3, pp.1-6.
4. Suter, M.B., Pesapane, F., Agazzi, G.M., Gagliardi, T., Nigro, O., Bozzini, A., Priolo, F., Penco, S., Cassano, E., Chini, C. and Squizzato, A., 2020. Diagnostic accuracy of contrast-enhanced spectral mammography for breast lesions: A systematic review and meta-analysis. *The Breast*, 53, pp.8-17.
5. Hall, F.M., Storella, J.M., Silverstone, D.Z. and Wyshak, G., 1988. Nonpalpable breast lesions: recommendations for biopsy based on suspicion of carcinoma at mammography. *Radiology*, 167(2), pp.353-358.
6. Zhi, H., Ou, B., Luo, B.M., Feng, X., Wen, Y.L. and Yang, H.Y., 2007. Comparison of ultrasound elastography, mammography, and sonography in the diagnosis of solid breast lesions. *Journal of ultrasound in medicine*, 26(6), pp.807-815.
7. Puglisi, F., Zuiani, C., Bazzocchi, M., Valent, F., Aprile, G., Pertoldi, B., Minisini, A.M., Cedolini, C., Londero, V., Piga, A. and Di Loreto, C., 2003. Role of mammography, ultrasound and large core biopsy in the diagnostic evaluation of papillary breast lesions. *Oncology*, 65(4), pp.311-315.
8. Jiang, Y., 2000. Classification of breast lesions in mammograms. *Handbook of medical imaging*, pp.341-357.
9. Menes, T.S., Rosenberg, R., Balch, S., Jaffer, S., Kerlikowske, K. and Miglioretti, D.L., 2014. Upgrade of high-risk breast lesions detected on mammography in the Breast Cancer Surveillance Consortium. *The American Journal of Surgery*, 207(1), pp.24-31.
10. Soo, M.S., Rosen, E.L., Baker, J.A., Vo, T.T. and Boyd, B.A., 2001. Negative predictive value of sonography with mammography in patients with palpable breast lesions. *American Journal of Roentgenology*, 177(5), pp.1167-1170.

11. Sickles, E.A., 1995. Management of probably benign breast lesions. *Radiologic Clinics of North America*, 33(6), pp.1123-1130.
12. Özdemir, A., Özdemir, H., Maral, I., Konuş, O., Yücel, S. and Işık, S., 2001. Differential diagnosis of solid breast lesions: contribution of Doppler studies to mammography and gray scale imaging. *Journal of ultrasound in medicine*, 20(10), pp.1091-1101.
13. Mahmood, T., Li, J., Pei, Y., Akhtar, F., Rehman, M.U. and Wasti, S.H., 2022. Breast lesions classifications of mammographic images using a deep convolutional neural network-based approach. *Plos one*, 17(1), p.e0263126.
14. Spinelli, L., Torricelli, A., Pifferi, A., Taroni, P., Danesini, G. and Cubeddu, R., 2005. Characterization of female breast lesions from multi-wavelength time-resolved optical mammography. *Physics in Medicine & Biology*, 50(11), p.2489.
15. Xing, D., Lv, Y., Sun, B., Xie, H., Dong, J., Hao, C., Chen, Q. and Chi, X., 2019. Diagnostic value of contrast-enhanced spectral mammography in comparison to magnetic resonance imaging in breast lesions. *Journal of Computer Assisted Tomography*, 43(2), pp.245-251.
16. Pamilo, M., Soiva, M., Anttinen, I., Roiha, M. and Suramo, I., 1991. Ultrasonography of breast lesions detected in mammography screening. *Acta radiologica*, 32(3), pp.220-225.
17. Frank, H.A., Hall, F.M. and Steer, M.L., 1976. Preoperative localization of nonpalpable breast lesions demonstrated by mammography. *New England Journal of Medicine*, 295(5), pp.259-260.
18. Thomas, A., Kümmel, S., Fritzsche, F., Warm, M., Ebert, B., Hamm, B. and Fischer, T., 2006. Real-time sonoelastography performed in addition to B-mode ultrasound and mammography: improved differentiation of breast lesions?. *Academic radiology*, 13(12), pp.1496-1504.
19. Drukker, K., Horsch, K. and Giger, M.L., 2005. Multimodality computerized diagnosis of breast lesions using mammography and Sonography. *Academic radiology*, 12(8), pp.970-979.
20. Pereira, R.D.O., Luz, L.A.D., Chagas, D.C., Amorim, J.R., Nery-Júnior, E.D.J., Alves, A.C.B.R., Abreu-Neto, F.T.D., Oliveira, M.D.C.B., Silva, D.R.C., Soares-Júnior, J.M. and Silva, B.B.D., 2020. Evaluation of the accuracy of mammography, ultrasound and magnetic resonance imaging in suspect breast lesions. *Clinics*, 75, p.e1805.
21. Sinkus, R., Siegmann, K., Xydeas, T., Tanter, M., Claussen, C. and Fink, M., 2007. MR elastography of breast lesions: understanding the solid/liquid duality can improve the specificity of contrast-enhanced MR mammography. *Magnetic Resonance in Medicine: An Official Journal of the International Society for Magnetic Resonance in Medicine*, 58(6), pp.1135-1144.
22. Madjar, H., 2010. Role of breast ultrasound for the detection and differentiation of breast lesions. *Breast Care*, 5(2), pp.109-114.
23. Rissanen, T.J., Mäkäräinen, H.P., Mattila, S.I., Karttunen, A.I., Kiviniemi, H.O., Kallioinen, M.J. and Kaarela, O.I., 1993. Wire localized biopsy of breast lesions: a review of 425 cases found in screening or clinical mammography. *Clinical radiology*, 47(1), pp.14-22.
24. Buchberger, W., Niehoff, A., Obrist, P., DeKoekkoek-Doll, P. and Dünser, M., 2000, August. Clinically and mammographically occult breast lesions: detection and classification with high-resolution sonography. In *Seminars in Ultrasound, CT and MRI* (Vol. 21, No. 4, pp. 325-336). WB Saunders.
25. Pediconi, F., Catalano, C., Occhiato, R., Venditti, F., Fraioli, F., Napoli, A., Kirchin, M.A. and Passariello, R., 2005. Breast lesion detection and characterization at contrast-enhanced MR mammography: gadobenate dimeglumine versus gadopentetate dimeglumine. *Radiology*, 237(1), pp.45-56.
26. Zuley, M.L., Bandos, A.I., Ganott, M.A., Sumkin, J.H., Kelly, A.E., Catullo, V.J., Rathfon, G.Y., Lu, A.H. and Gur, D., 2013. Digital breast tomosynthesis versus supplemental diagnostic mammographic views for evaluation of noncalcified breast lesions. *Radiology*, 266(1), pp.89-95.
27. Posso, M., Alcántara, R., Vázquez, I., Comerma, L., Baré, M., Louro, J., Quintana, M.J., Román, M., Marcos-Gragera, R., Vernet-Tomas, M. and Saladie, F., 2022. Mammographic features of benign breast lesions and risk of subsequent breast cancer in women attending breast cancer

- screening. *European Radiology*, 32(1), pp.621-629.
28. Kamal, R.M., Helal, M.H., Wessam, R., Mansour, S.M., Godda, I. and Alieldin, N., 2015. Contrast-enhanced spectral mammography: Impact of the qualitative morphology descriptors on the diagnosis of breast lesions. *European journal of radiology*, 84(6), pp.1049-1055.
29. Floery, D., Helbich, T.H., Riedl, C.C., Jaromi, S., Weber, M., Leodolter, S. and Fuchsjaeger, M.H., 2005. Characterization of benign and malignant breast lesions with computed tomography laser mammography (CTLM): initial experience. *Investigative radiology*, 40(6), pp.328-335.
30. Yu, S., Liu, L., Wang, Z., Dai, G. and Xie, Y., 2019. Transferring deep neural networks for the differentiation of mammographic breast lesions. *Science China Technological Sciences*, 62, pp.441-447.